

CLINICAL QUESTIONS EXTREME CURRENTS SYNDROME MIRIZZI

Usarov Muxriddin Shuxratovich, Jurayev Kamoliddin Danabaevich Umarqulov
Zabur Zafarjonovich, G'aybullayev Sherzod Obid o'g'li Nurmurzaev Zafar Narbay ugli,
Baratova Guliruxsiyo Qahhor qizi, Zarpullayev Javohir Salimjon ugli.

Samarkand State Medical University. Samarkand, Uzbekistan.

<https://doi.org/10.5281/zenodo.11171048>

Abstract: Purpose of the study. Demonstrate two clinical observations of the unfavorable course of Mirizzi syndrome.

Materials and methods. This work presents two clinical observations of the extreme course Mirizzi syndrome.

Results. In the first observation, the reactive course of Mirizzi I syndrome with a pronounced general systemic response of the body to endogenous infection was considered. In the second observation, data are considered that characterize those who have a variant of the course of Mirizzi V syndrome b.

Conclusion. Timely diagnosis of Mirizzi syndrome and determination of the optimal method for further treatment may reduce the risk of intraoperative injury.

Keywords: Mirizzi syndrome, Mirizzi syndrome type 5, complication of cholelithiasis, bile changeable obstruction

КЛИНИЧЕСКИЕ ВОПРОСЫ, СИНДРОМ КРАЙНИХ ТЕЧЕНИЙ МИРИЗЗИ

Аннотация: Цель исследования. Продемонстрировать два клинических наблюдения неблагоприятного течения синдрома Мириizzi.

Материалы и методы. В данной работе представлены два клинических наблюдения крайнего течения синдрома Мириizzi.

Полученные результаты. В первом наблюдении рассматривалось реактивное течение синдрома Мириizzi I с выраженным общесистемным ответом организма на эндогенную инфекцию. Во втором наблюдении рассматриваются данные, характеризующие лиц, имеющих вариант течения синдрома Мириizzi V б.

Заключение. Своевременная диагностика синдрома Мириizzi и определение оптимального метода дальнейшего лечения позволяют снизить риск интраоперационной травмы.

Ключевые слова: синдром Мириizzi, синдром Мириizzi 5 типа, осложнение желчнокаменной болезни, желчевыводящая обструкция.

INTRODUCTION

Mirizzi syndrome (SM) is one of the most severe complications of cholelithiasis (GSD), which includes the formation of biliary and biliodigestive fistulas. SM occurs in 0.2–5.0% of patients [1,2,4,5]. In developed Western countries, the syndrome occurs in less than 1% of patients, in underdeveloped countries - from 4.7 to 5.7% [6]. Mortality in this disease is 11-14% [2,3,4]. Strictures of hepaticoholedochus and residual choledocholithiasis in the late postoperative period were observed in 13-14% of patients [2,3,4].

MAIN PART

Type I CM implies compression of the bile duct by a gallstone wedged into the neck of the gallbladder or cystic duct. Type II consists of a cholecystobiliary fistula resulting from the erosion of the bile duct wall by gallstone. The fistula should include less than one third of the

circumference of the bile duct. Type III consists of a cholecystobiliary fistula involving up to two-thirds of the circumference of the bile duct. Type IV presents a cholecysto-biliary fistula with complete destruction of the bile duct wall with the gallbladder completely merging into one bile duct, forming a single structure without any recognizable landmarks between both bile tree structures. Type V includes a cholecysto-small bowel fistula along with any other type of CM [7,8]. Type Va is a cholecysto-small intestinal fistula without gallstone intestinal obstruction, Vb is a cholecysto-small intestinal fistula complicated by gallstone intestinal obstruction [6]. merging completely into one bile duct, forming a single structure without any recognizable landmarks between both structures of the bile tree. Type V includes a cholecysto-small bowel fistula along with any other type of CM [7,8]. Type Va is a cholecysto-small intestinal fistula without gallstone intestinal obstruction, Vb is a cholecysto-small intestinal fistula complicated by gallstone intestinal obstruction [6]. merging completely into one bile duct, forming a single structure without any recognizable landmarks between both structures of the bile tree. Type V includes a cholecysto-small bowel fistula along with any other type of CM [7,8]. Type Va is a cholecysto-small intestinal fistula without gallstone intestinal obstruction, Vb is a cholecysto-small intestinal fistula complicated by gallstone intestinal obstruction [6].



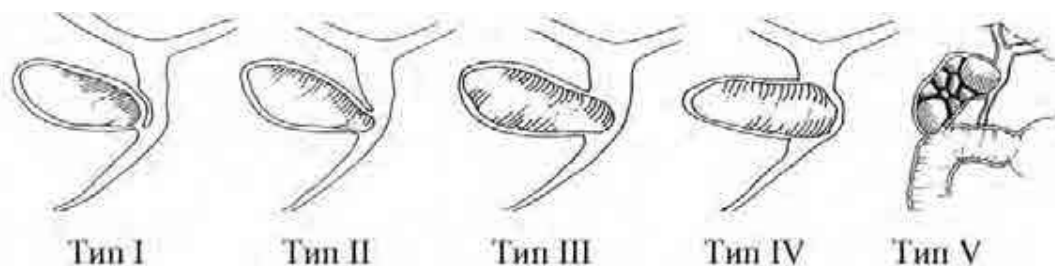

Clinical observation No. 1. Patient K. was admitted to the 1st clinic of SamMI on October 29, 2017 with a diagnosis of moderate viral hepatitis. Complaints of yellowness of the sclera, pruritus, dull epigastric pain, dark color urine. Sick more than 2 weeks, when skin itching appeared, yellowness of the sclera. Examined on an outpatient basis. In the blood, hyperbilirubinemia is $82.9 \mu\text{mol} / \text{l}$ due to the direct fraction, ALT is 212 units / l. Somatically healthy. Medicinal and allergic anamnesis are not burdened. Contact with infectious patients and blood transfusion denies. A condition of moderate severity. The skin is icteric, the sclera of the eyes are yellow. Vesicular breathing, no wheezing. Hemodynamics are stable. The abdomen is soft and painless. Blood test: total bilirubin - $62.3 \mu\text{mol} / \text{l}$; ALT-179 units / l, ESR-32 mm / h. Preliminary diagnosis: "Viral hepatitis, icteric form?" Ultrasound of the abdominal cavity 05.11.17 - liver: visualization is indistinct, slightly increased, echogenicity is slightly increased. Increased echogenicity walls vessels in gate liver (vessels in the gate of the liver are not clearly differentiated). Portal vein visualization is indistinct, diameter 12 mm. Gallbladder: visualization is indistinct, contours are uneven. Kink in the upper third. Dimensions 102x44. The upper third is not clearly visualized. Content inhomogeneous, the neck is not differentiated. The walls are unevenly thickened. The echogenicity of the walls is increased. A displaced group of calculi with a maximum size of 18 mm is indistinctly located, and one fixed in the projection top thirds necks size 20 mm. Intrahepatic ducts not expanded, expanded equity ducts, choledoch not clearly differentiated. Pancreas: the contours are uneven, indistinct, the head is slightly enlarged, echogenicity is moderately increased, the structure is diffusely heterogeneous. The spleen is within normal limits. Diagnosis: "Cholelithiasis. Chronic calculous cholecystitis, exacerbation. Chronic

pancreatitis, exacerbation. Obstructive jaundice. " 05.11.17 transferred to the surgical department for further treatment. After preoperative preparation and improvement of the patient's condition on 08.11.17, laparoscopy was performed. Found a gallbladder of purple color, the walls are thickened, tense. Puncture performed - from the lumen evacuated near 100 ml of light liquid, no bile. In the area of the neck is determined by the cartilaginous density of the infiltrate, the walls of the stomach and duodenum (duodenum) are tightly adhered to the neck of the gallbladder, hepato-duodenal ligament. Conversion completed. Palpation in the area of the neck of the gallbladder, the gate of the liver is determined by a dense, little displaceable education near ten cm diameter. The antrum of the stomach and duodenum are involved in the infiltrate. In the lumen of the bladder, multiple calculi about 0.5 cm in diameter are palpated, the walls of the gallbladder are cartilaginous, and purple in color. The neck of the gallbladder is tightly adhered to the wall of the duodenum. Acutely, the intestine is separated from the wall of the gallbladder. During dissection of adhesions, the intestinal wall was opened, the defect was sutured with a two-row continuous suture. A probe was introduced into the horizontal branch of the duodenum. Gall bladder highlighted of infiltration. In the projection of the bifurcation of the ducts, a round, dense formation of about 3.0 cm in diameter is determined by palpation. Isolation of elements of the liver gate is impossible due to the pronounced density of tissues, a high risk of damage to the main structures of the liver gate. Cholecystectomy from the cervix. Hemostasis. Drainage to the operation area. Layered sutures on the wound. Diagnosis after surgery: "ZhKB, empyema of the gallbladder, CM I, cancer of the gallbladder, liver hilus, tumor Klatskina from germination in wall of KDP (?) ". IN in the postoperative period from 09.11.17 to 10.11.17 a state of moderate severity. Complaints on pain in areas postoperative suture, in the abdomen on the right, shortness of breath. Hemodynamics are stable, the tongue is clean, moist, the abdomen is symmetrical, swollen, soft, painful in the area of the postoperative wound. The drainage is serous-hemorrhagic. Indicators of blood tests are within normal limits, with the exception of hyper-transaminasemia (ALT - 137 units / l; AsAT - 98 units / l). 11.11.17 - serious condition, pulse 103 beats / min., NPV 27, blood pressure 110/60 mm Hg. Art. Against the background of ongoing therapy without significant positive dynamics, hemodynamics are unstable. On a chest x-ray, the dome of the diaphragm is high on the right. Heart sounds are muffled, rhythmic. Tongue dry, clean. On the nasogastric tube - a light cloudy discharge. The dressings are dry, in the area of the drainage the dressing is slightly soaked with discharge with an admixture of bile. Near the drainage from the subcutaneous tissue, when pressed, a discharge of yellow color comes in, with an intestinal odor. The discharge is light along the drain. Considering the patient's condition, the failure of the duodenal sutures was not excluded. The patient was transferred to the ICU. With ultrasound: fluid in the right subhepatic space is determined, the intestines are moderately swollen, sluggish peristalsis. There are signs of incipient phlegmon of the anterior abdominal wall, diffuse peritonitis. Blood test 11.11.17: Ht -37.1; platelets - 137x10⁹; leukocytes - 1.5 x10⁹; ESR - 37 mm / h; urea - 15.9 mmol / l; creatinine - 194.2 μmol / l; total bilirubin - 19.8 μmol / l; ALT - 107 units / l, AST - 76 units / l. General urine analysis 11.11.17 - protein 1.0, erythrocytes 4–8, hyaline cylinders 3–5, bacteria +. 11.11.17 when viewed at 17:00: pulse - 130, NPV - 22, CVP - 50 mm water column, BP - 98/60, SpO₂–92%. Temperature - 36.7. The patient's condition was assessed as severe, unstable, caused by SIRS, severe sepsis, multiple organ failure syndrome against the background of the underlying disease and the postoperative period, secondary water-electrolyte and metabolic disorders. 11.11.17 an emergency operation was performed: relaparotomy, resection of the pyloric stomach, with separation of the duodenum, gastroenteroanastomosis end to side, enteroenteroanastomosis side to

side, sanitation, drainage of the abdominal cavity, drainage of the fiber of the anterior abdominal wall. Diagnosis: Inconsistency of the duodenal seams, diffuse biliary peritonitis, phlegmon of the anterior abdominal wall. 11/12/17 - the condition is extremely serious, blood pressure is not determined, pulse 128 beats / min., Temperature 39.5. A state with negative dynamics (progression of cardiovascular, renal failure, due to the course of refractory septic shock). Mechanical ventilation. Medication sleep (GHB). Febrile fever (antipyretics are ineffective). Hemorrhagic discharge along the drains. The abdomen is not swollen, soft. The dressing is dry. Peristalsis is not heard. There is no urination through the catheter (against the background of saluretic stimulation). AT 02.

Final clinical diagnosis: Cholelithiasis. Empyema of the gallbladder. Mirizzi's syndrome I. Gallbladder cancer (?). Cancer of the liver hilum (?). Klatskin's tumor with germination into the wall of the 12th intestine (?). Inconsistency of the sutures of the duodenum, diffuse biliary peritonitis, phlegmon of the anterior abdominal wall. Autopsy revealed signs of septic shock, acute cardiovascular failure.

The observation considered the acute course of the formation of a biliodigestive fistula with a pronounced general systemic reaction of the body to endogenous infection.

In the second observation, we studied the features characterizing the variant of the flow of the SM Vb. Patient Ch., 72 years old, was admitted to the emergency room of the 1st clinic of SamMI on 20.07.18 with complaints of dull pain between the shoulder blades, which appeared 07/11/18 after an error in the diet. From 2010 to 2017, the patient was treated on an outpatient basis for ischemic heart disease, grade II hypertension, atherosclerotic cardiosclerosis. In 2015, an ultrasound scan revealed gallstone disease, chronic calculous cholecystitis, without exacerbation. Ultrasound of the abdominal cavity on admission: signs of chronic pancreatitis, cholelithiasis. Plain X-ray of the abdominal cavity: there is no free gas and liquid in the abdominal cavity. Blood test: leukocytosis (11.3×10^9), other indicators are within normal limits. Urine analysis: specific gravity - 1030, protein - 0.2 g / l, leukocytes 6-10 in the field of view, er - 0. Indications for hospitalization were not identified. 07/21/18 re-delivered to the emergency room of the city hospital and hospitalized with a diagnosis of cholelithiasis. Acute cholecystitis ". At the time of admission, the condition is of moderate severity, complaints of constant pain in the epigastrium, right hypochondrium, nausea, vomiting. The skin is of normal color and moisture, there is no icterus of the sclera. Pulse 80 beats / min. The abdomen is soft, not swollen, painful in the epigastrium. The gallbladder is undetectable. Ortner's symptom is indistinct. Plain X-ray of the abdominal cavity: liquid levels, no free gas. Gallbladder calculus. Conservative therapy was prescribed. Abdominal ultrasound (07/23/12): liver, pancreas, spleen, kidneys - no features. The gallbladder is 8.6x3.9 cm, the walls are 0.4 cm, infiltrated. In the cavity there is thick bile, multiple calculi up to 2.8 cm. A hypoechoic formation of 2.7x2.0 cm is adjacent to the bladder neck - an abscess? The patient is given barium. On Rg-graphy of the abdominal cavity after 5 hours, the filling with barium of the gallbladder, common bile duct, stomach is determined. Partially barium enters the small intestine in small quantities, there is a difference in the diameter of the intestine at the level of the vertical part of the duodenum. Diagnosis "Cholelithiasis. High small intestinal gallstone obstruction. " Emergency operation 07/24/12: under the ETN made an upper-median laparotomy. The gallbladder is undetectable. No effusion. There is a dense scar tissue infiltrate between the right lobe of the liver and the duodenum. There are no signs of inflammation. In the vertical branch of the duodenum, a dense calculus measuring 5x3.5 cm is determined. Acute high small intestinal gallstone obstructive obstruction is diagnosed. Gastrotomy in the antrum of the

stomach. An attempt was made to displace the stone into the stomach. With multiple attempts, it failed. Then an attempt was made to displace the stone into the small intestine, but in the area of the Treitz ligament, due to a discrepancy between the diameter of the intestine and the stone, this was not possible. The deserosed area of the initial part of the jejunum 1–2 cm was sutured with gray-serous sutures. Again, the stone is displaced proximally. After mobilization of the duodenum according to Kocher, with great technical difficulties due to the large size of the stone, it was possible to remove the stone from the gastrotomy opening with a clamp. Revision of the duodenum in the upper third of its vertical branch revealed a defect of the lateral wall 1.5–2 cm in diameter. With technical difficulties, the duodenal defect was sutured with a double-row suture. Taking into account the fact of damage to the duodenum, after suturing the gastrotomy opening, a posterior colic gastroenteroanastomosis with Brown's entero-enteroanastomosis was formed. At the end of the operation, a scanty leakage of bile was revealed in the area of the supposed internal vesico-intestinal fistula. It is technically impossible to establish the source. Placed drains to the place of bile leakage, along the right lateral canal and into the small pelvis. Layered suture of the wound. Diagnosis: Cholelithiasis. Mirizzi syndrome Vb. Acute gallstone small bowel obstruction. After the operation, the patient was transferred to the Department of Anesthesiology and Reanimation (OAR). In the postoperative period, antibacterial and infusion therapy was carried out. From 25.07.18 to 29.07.18, the general condition of moderate severity, stable. Complaints of moderate pain in the area of postoperative wounds. When dressing - a median wound, the bandage is blue-green in places, a scanty serous effusion was discharged along the drains. The condition is regarded as a developing biliary fistula. From 30.07.18 to 03.08.18 with daily examination: complaints of moderate pain in the postoperative area, the condition is severe, stable. On 07/31/18, a small amount of pus-like discharge from the small pelvis appeared around the drainage. A suture was removed in the middle third of the midline wound. Up to 20 ml of hemorrhagic fluid was released. The probe revealed a defect in the aponeurosis - a fixed eventration. Through the upper drainage - from the duodenum, cloudy, with a hemorrhagic component, discharge, up to 100 ml / day. 08/03/18 - 08/10/18 - improvement of the condition. Abdominal pains have decreased. Condition of moderate severity. There was no chair. The gases escape. 08/12/18, there was vomiting after eating. The general condition is serious. Through a gastric tube, the stomach was washed, up to 500 ml of stagnant contents were removed. The catheter removed 100 ml of blood-stained urine. The patient has hematuria of unknown origin. 08/13/18 the patient's condition is serious, conscious, adequate, the skin is grayish, blood pressure 100/160 mm Hg. Art., pulse 80 beats / min.; CBD negative; the belly is soft. Intestinal discharge enters through the duodenal fistula. In clinical and biochemical parameters, leukocytosis with neutrophilic shift, hypoproteinemia, moderate hyperkalemia, hyponatremia, azotemia. On August 15, 2018, the patient underwent laser blood irradiation, without complications. FECS 15.08.18 .: through gastroenteroanastomosis (edematous with fibrin deposits), the apparatus is inserted 25 cm into the jejunum. The conductor was abandoned. 08/15/18 at 18: 00 the patient suffered cardiac arrest due to increasing multiple organ failure. Transferred to mechanical ventilation. Death was pronounced on 15.08.18 at 18:30. Diagnosis. The underlying disease. Cholelithiasis. Mirizzi syndrome Vb. The state of post-aparotomy, gastrotomy, removal of a stone from the duodenum, the formation of gastroenteroanastomosis from 24.07.18. Concomitant diseases. Ischemic heart disease. Atherosclerotic cardiosclerosis. Atrial fibrillation, permanent form. CH II. Complication of the underlying disease. External duodenal fistula. TELA. Progressive multiple organ failure: cardiovascular, hepatic, renal failure. gastrotomy, removal of a stone from the duodenum, the

formation of gastroenteroanastomosis from 24.07.18, Concomitant diseases. Ischemic heart disease. Atherosclerotic cardiosclerosis. Atrial fibrillation, permanent form. CH II. Complication of the underlying disease. External duodenal fistula. TELA. Progressive multiple organ failure: cardiovascular, hepatic, renal failure. gastrotomy, removal of a stone from the duodenum, the formation of gastroenteroanastomosis from 24.07.18, Concomitant diseases. Ischemic heart disease. Atherosclerotic cardiosclerosis. Atrial fibrillation, permanent form. CH II. Complication of the underlying disease. External duodenal fistula. TELA. Progressive multiple organ failure: cardiovascular, hepatic, renal failure.

CONCLUSION

In both cases presented, an extreme course of Mirizzi's syndrome was demonstrated, fatal.

Literatures

1. Abdurakhmanovich, K. O. (2023). Options for diagnosing polycystic kidney disease. *Innovation Scholar*, 10(1), 32-41.
2. Abdurakhmanovich, K. O., & Javlanovich, Y. D. (2023). COMPARISON OF MRI WITH DIAGNOSTIC KNEE ARTHROSCOPY FOR EVALUATING MENISCAL TEARS. *Zeta Repository*, 4(04), 10-18.
3. Abduraxmanov D. et al. CRITERIA FOR CHOOSING PLASTIC SURGERY IN PATIENTS WITH POSTOPERATIVE VENTRAL HERNIAS AND ABDOMINOPTOSIS //Science and Innovation. – 2022. – T. 1. – №. 5. – C. 56-61.
4. Abduraxmanov D. et al. FEATURES OF HERNIOPLASTY AND ABDOMINOPLASTY IN PATIENTS WITH POSTOPERATIVE VENTRAL HERNIA AND ABDOMINOPTOSIS //Science and innovation. – 2022. – T. 1. – №. 5. – C. 33-40.
5. ABDURAXMANOV D. S. H. et al. Criteria for choosing surgical treatment of patients with ventral hernias and obesity //International Journal of Pharmaceutical Research (09752366). – 2020. – T. 12. – №. 3.
6. Alievich A. I. et al. МЕТОДОЛОГИЧЕСКИЕ ПРИНЦИПЫ ЧРЕСКОЖНО-ЧРЕСПЕЧЕНОЧНОЙ МИКРОХОЛЕЦИСТОСТОМИИ ПОД УЛЬТРАЗВУКОВЫМ КОНТРОЛЕМ //JOURNAL OF BIOMEDICINE AND PRACTICE. – 2023. – T. 8. – №. 5.
7. Alimdjanovich, Rizayev Jasur, et al. "Start of Telemedicine in Uzbekistan. Technological Availability." *Advances in Information Communication Technology and Computing: Proceedings of AICTC 2022*. Singapore: Springer Nature Singapore, 2023. 35-41.
8. Davlatov S. et al. Current State of The Problem Treatment of Mirizzi Syndrome (Literature Review) //International Journal of Pharmaceutical Research (09752366). – 2020.
9. Gaybullaev S. O., Fayzullayev S. A., Khamrakulov J. D. Cholangiocellular Cancer Topical Issues of Modern Ultrasound Diagnosis //Central Asian Journal of Medical and Natural Science. – 2023. – T. 4. – №. 3. – C. 921-928.
10. Khamidov O. A., Ataeva S. K., Nurmurzaev Z. N. U. PATHOLOGY OF LOWER EXTREMITY VEINS IN OSTEOARTHRITIS OF KNEE JOINTS //Academic research in educational sciences. – 2022. – T. 3. – №. 5. – C. 964-976.
11. Khamidov O. A., Shodmanov F. J. Computed Tomography and Magnetic Resonance Imaging Play an Important Role in Determining the Local Degree of Spread of Malignant Tumors in the Organ of Hearing //Central Asian Journal of Medical and Natural Science. – 2023. – T. 4. – №. 3. – C. 929-939.

12. Khamidov Obid Abdurakhmanovich and Gaybullaev Sherzod Obid ugli 2023. Telemedicine in oncology. Science and innovation. 3, 4 (Aug. 2023), 36–44.
13. Khamidov Obid Abdurakhmanovich, Gaybullaev Sherzod Obid ugli 2023. COMPARATIVE ANALYSIS OF CLINICAL AND VISUAL CHARACTERISTICS OF OSTEOMALACIA AND SPONDYLOARTHRITIS. Science and innovation. 3, 4 (May 2023), 22–35.
14. Khamidov Obid Abdurakhmanovich, Gaybullaev Sherzod Obid ugli and Yakubov Doniyor Jhavlvanovich 2023. Переход от мифа к реальности в электронном здравоохранении. Boffin Academy. 1, 1 (Sep. 2023), 100–114.
15. N., Nurmurazayev Z., Abduqodirov Kh. M., and Akobirov M. T. 2023. “Transabdominal Ultrasound for Inflammatory and Tumoral Diseases Intestine: New Possibilities in Oral Contrasting With Polyethylene Glycol”. Central Asian Journal of Medical and Natural Science 4 (3), 973-85. <https://cajmns.centralasianstudies.org/index.php/CAJMNS/article/view/1606>.
16. Nurmurazayev Z.N.; Suvonov Z.K.; Khimmatov I.Kh. Ultrasound of the Abdominal Cavity. JTCOS 2022, 4, 89-97.
17. RAKHMANOV K. E., DAVLATOV S. S., ABDURAXMANOV D. S. H. Correction of albendazole disease after echinococcectomy of the liver //International Journal of Pharmaceutical Research (09752366). – 2020. – T. 12. – №. 3.
18. Yakubov, D. J., & Pirimov, U. N. (2023). Vergleich der Ergebnisse von Ultraschall und MRT bei der Diagnose von Schäden am Meniskus des Kniegelenks. New Central Asian Science Journal, 6(5), 3-11.
19. Абдурахманов Д. Ш., Олимджонзода Х. Л. Эволюция методов диагностики и хирургического лечения эхинококкоза печени //Достижения науки и образования. – 2020. – №. 16 (70). – С. 70-76.
20. Абдурахманов Д. Ш., Хайдарова Л. О. Алгоритм ведения больных с эхинококкозом печени //Вопросы науки и образования. – 2020. – №. 41 (125). – С. 92-103.
21. Абдурахманов Д. Ш., Хайдарова Л. О. Качество жизни больных, перенесших эхинококкэктомия из печени //Вопросы науки и образования. – 2020. – №. 41 (125). – С. 81-91.
22. Арзиев И.А., Рустамов С.У., Нурмурзаев З.Н.Методологические принципы чрескожно-чреспеченочной микрохолецистостомии под ультразвуковым контролем // Биомедицина ва амалиёт журнали. - 2023. - Том 1, № 5. – С. 280-285.
23. Арзиев И.А., Рустамов С.У., Нурмурзаев З.Н.Применение методик навигационной хирургии в лечении больных острым холециститом // Биология ва тиббиёт муаммолари. - 2023. - №5 (148). - С. 124-127.
24. Курбаниязов З. Б. и др. Эффективность приоритетного использования миниинвазивных вмешательств в хирургическом лечении осложненных форм острого холецистита //Вестник экстренной медицины. – 2022. – Т. 15. – №. 6. – С. 11-14.
25. Курбаниязов З.Б., Хамидов О.А., Нурмурзаев З.Н.Навигационные методы и рентген-хирургия в лечении осложненных форм желчнокаменной болезни // Методические рекомендации. - Самарканд, 2023. - 20 с.
26. Курбаниязов З.Б., Шоназаров И.Ш., Хамидов О.А., Нурмурзаев З.Н.Роль диапневтических, эндоскопических методов и рентгенхирургии в лечении осложненных форм желчнокаменной болезни // Биология ва тиббиёт муаммолари. - 2022. - №1 (140). - С. 124-127.

27. Нурмурзаев З. Н. У., Жураев К. Д., Гайбуллаев Ш. О. У. ТОНКОИГОЛЬНАЯ АСПИРАЦИОННАЯ ЦИТОЛОГИЯ ПОД УЛЬТРАЗВУКОВЫМ КОНТРОЛЕМ В ДИАГНОСТИКЕ ЗАБРЮШИННЫХ ОБРАЗОВАНИЙ: ИССЛЕДОВАНИЕ 85 СЛУЧАЕВ // Academic Research in Educational Sciences. – 2023. – Т. 4. – №. 4. – С. 126-133.
28. Нурмурзаев, З. Н., Жураев, К. Д., & Гайбуллаев, Ш. О. (2023). ТОНКОИГОЛЬНАЯ АСПИРАЦИОННАЯ ЦИТОЛОГИЯ ПОД УЛЬТРАЗВУКОВЫМ КОНТРОЛЕМ В ДИАГНОСТИКЕ ЗАБРЮШИННЫХ ОБРАЗОВАНИЙ: ИССЛЕДОВАНИЕ 85 СЛУЧАЕВ. Academic Research in Educational Sciences, 4(4), 126–133.
29. Ризаев Э.А., Курбаниязов З.Б. Программа для выбора способа хирургического лечения больных с осложненными формами желчекаменной болезни с применением лапароскопических методов и рентген хирургии. Агентство по интеллектуальной собственности Республики Узбекистан, 2023. DGU № 24722.
30. Ризаев Э.А., Курбаниязов З.Б., Абдурахманов Д.Ш., Нурмурзаев З.Н. Клиническая эффективность миниинвазивных методов хирургического лечения острого холецистита у больных старше 60 лет // Finland, Helsinki international scientific online conference. "Sustainability of education socio-economic science theory" April 7th 2023. HELSINKI. Pg. 27-28.
31. Ризаев Э.А., Курбаниязов З.Б., Абдурахманов Д.Ш., Нурмурзаев З.Н. Оптимизация методов хирургического лечения обструктивного холангита у больных пожилого и старческого возраста // Finland, Helsinki international scientific online conference. "Sustainability of education socio-economic science theory" April 7th 2023. HELSINKI. Pg. 29-30.
32. Ризаев Э.А., Курбаниязов З.Б., Мамаражабов С.Э., Нурмурзаев З.Н., Абдурахманов Д.Ш. Surgery of Cholelithiasis in Patients Older Than 60 Years // Texas Journal of Medical Science Volume. – 2023. Vol. 18, Issue 04. P. 25-29.
33. Ризаев Э.А., Курбаниязов З.Б., Мамаражабов С.Э., Нурмурзаев З.Н., Абдурахманов Д.Ш. Features of surgical correction of complicated forms of cholelithiasis in the elderly and senile age // Texas Journal of Medical Science Volume. – 2023. Vol. 18, Issue 04. P. 17-24.
34. Ризаев Э.А., Курбаниязов З.Б., Мамаражабов С.Э., Нурмурзаев З.Н., Абдурахманов Д.Ш. Аспекты хирургии желчнокаменной болезни у больных пожилого старческого возраста // Журнал гепато-гастроэнтерологических исследований. – 2023. - №1 (134) – С. 43-48.
35. Ризаев Э.А., Курбаниязов З.Б., Нурмурзаев З.Н., Олимжонova Ф.Ж. The Effectiveness of Staged Surgical Tactics for the Treatment of Complicated Forms of Cholelithiasis in Elderly and Senile Patients // American Journal of Medicine and Medical Sciences. – 2023. - N 13(5). – P. 586-592.
36. угли Нурмурзаев З. Н., Жураев К. Д., угли Гайбуллаев Ш. О. ТОНКОИГОЛЬНАЯ АСПИРАЦИОННАЯ ЦИТОЛОГИЯ ПОД УЛЬТРАЗВУКОВЫМ КОНТРОЛЕМ В ДИАГНОСТИКЕ ЗАБРЮШИННЫХ ОБРАЗОВАНИЙ: ИССЛЕДОВАНИЕ 85 СЛУЧАЕВ.
37. угли, Химматов Ислон Хайрулло, Сувонов Зуфар Кахрамон угли, and Умаркулов Забур Зафаржонович. 2023. "Визуализация Множественной Миеломы". Central Asian Journal of Medical and Natural Science 4 (3), 906-16. <https://cajmns.centralasianstudies.org/index.php/CAJMNS/article/view/1597>.
38. Шоназаров И.Ш., Курбаниязов З.Б., Нурмурзаев З.Н. Этапное лечение острого холангита с предварительной декомпрессией желчных протоков // International Journal of Education, Social Science & Humanities. FARS Publishers: 11 P. 817-824.